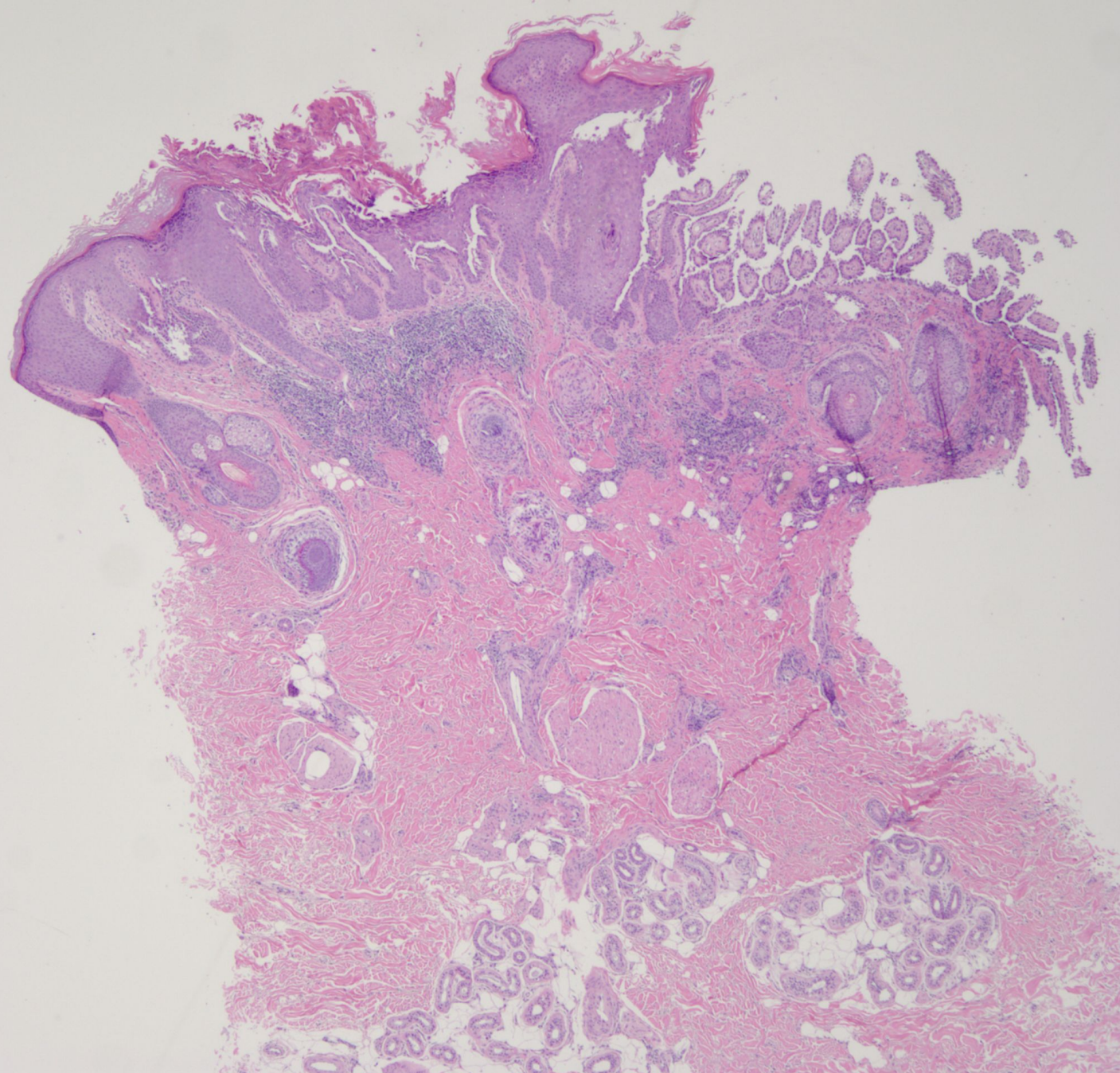
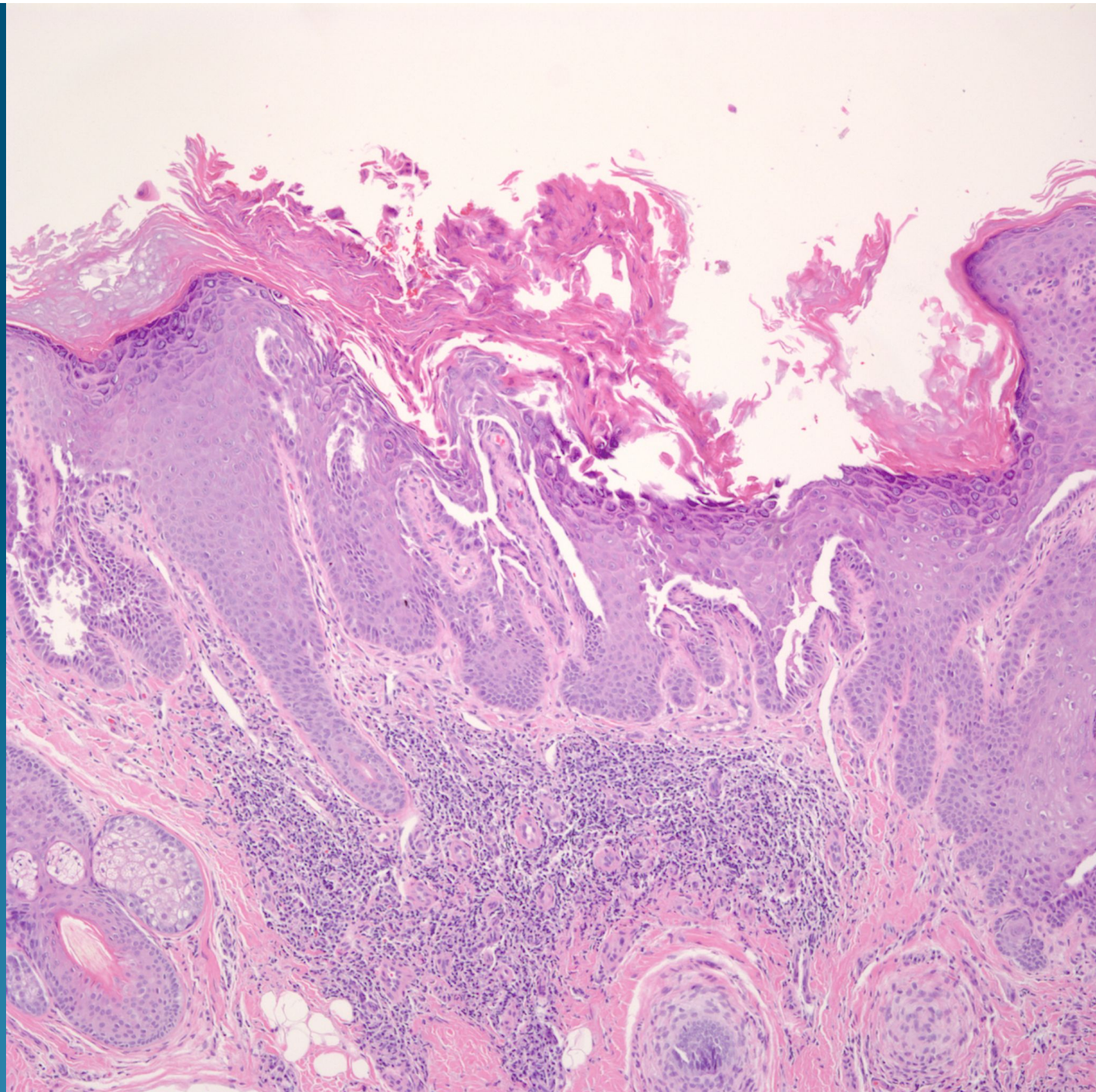
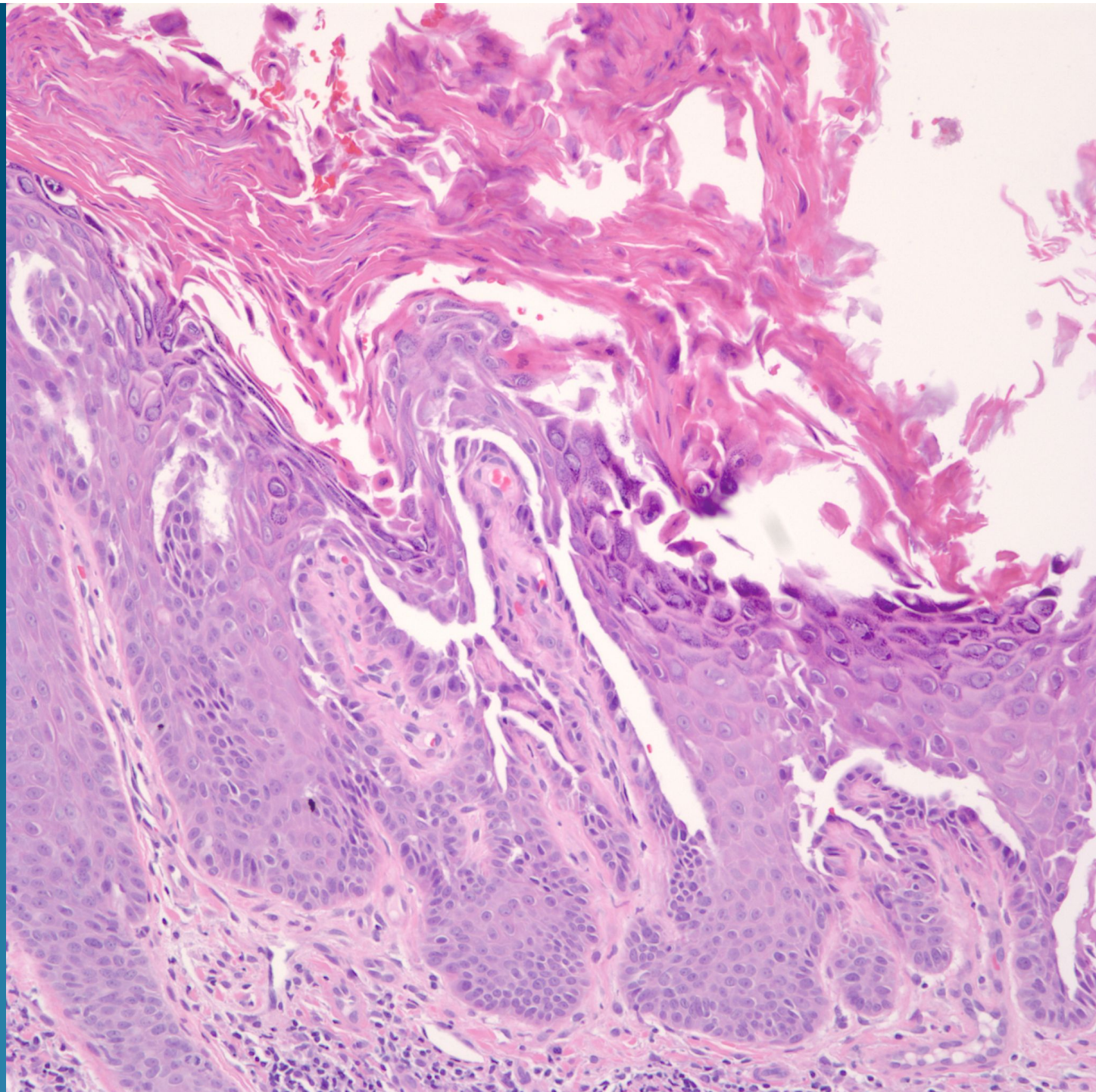
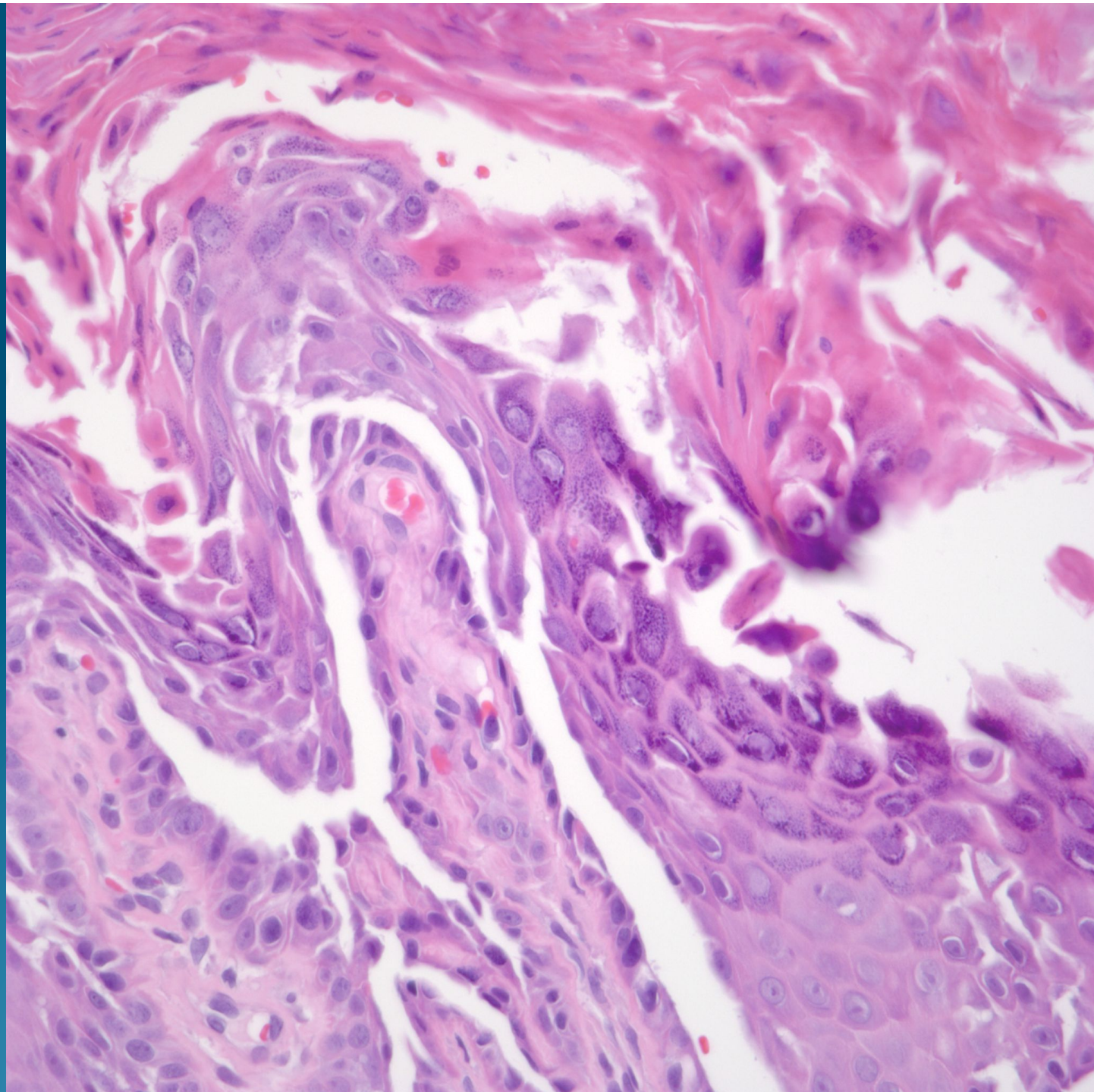








What is the best diagnosis?

- A. Darier's disease
- B. Hailey-Hailey disease
- C. Pemphigus vulgaris
- D. Pemphigus foliaceus
- E. Paraneoplastic pemphigus

Darier's disease

Pearls



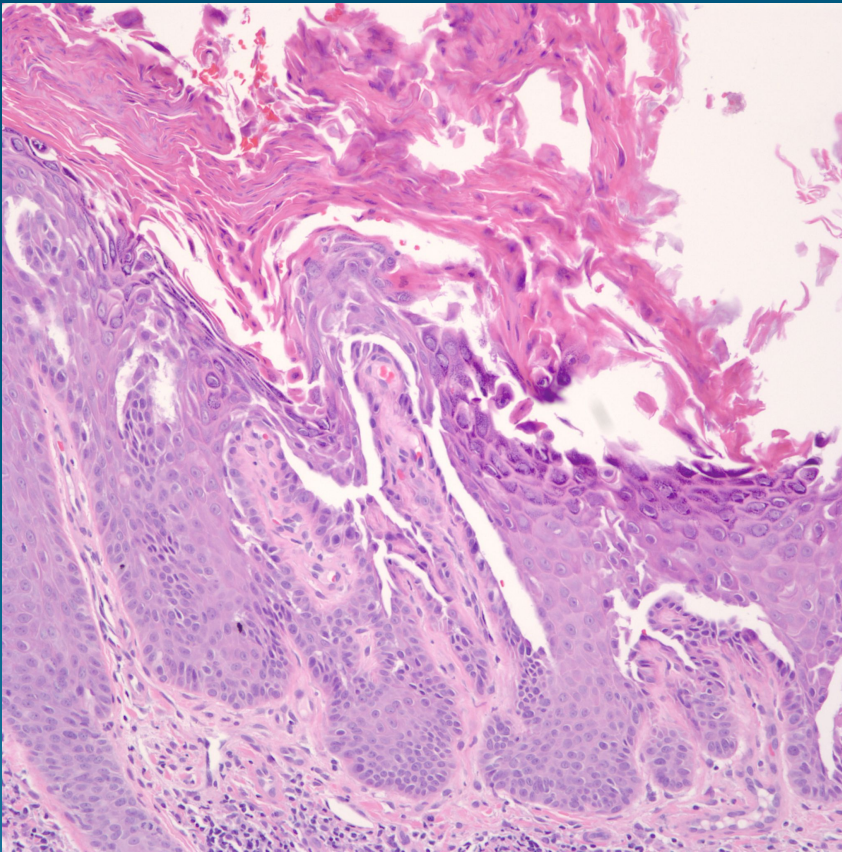

- Intraepidermal acantholysis with corns and cord grains
- Variable epidermal hyperplasia
- Minimal inflammatory cell infiltrate
- Clinical-pathological correlation
- DDX: Warty dyskeratoma, Grover's disease